

VESTIBULAR DEEPENING WITH PRF

PATIENT NAME: Mr. D. N.

AGE: 27

GENDER: M

OPD NO: 251115

DIAGNOSIS: Generalized dental biofilm induced gingivitis in an intact periodontium with mucogingival deformities and condition with lack of keratinized gingiva and decreased vestibular depth with mandibular labial vestibule.

TREATMENT DONE: Vestibular deepening procedure using PRF with mandibular labial vestibule.



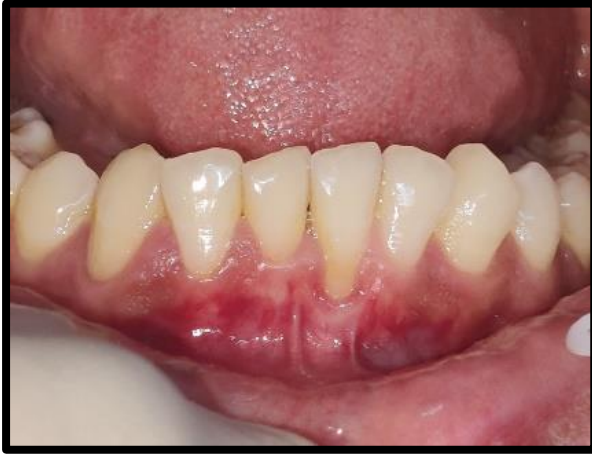

MANDIBULAR LABIAL VESTIBULE



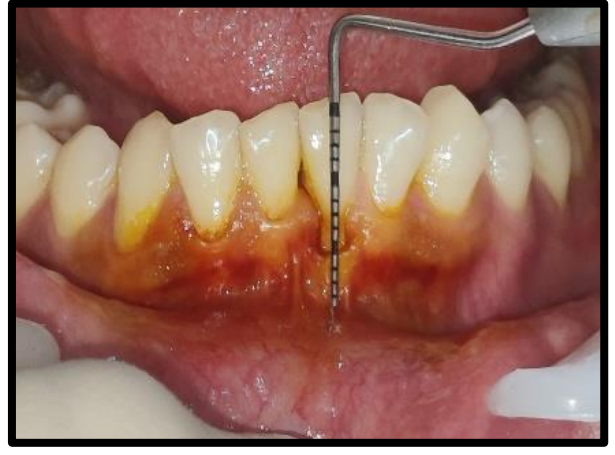

DEPTH OF LABIAL VESTIBULE



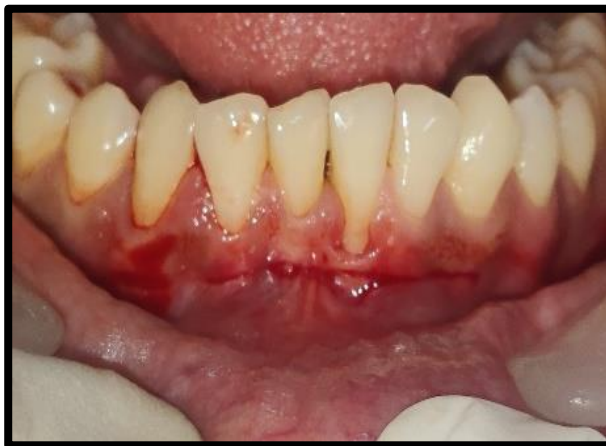

A HORIZONTAL INCISION GIVEN AWAY FROM THE GINGIVAL MARGIN



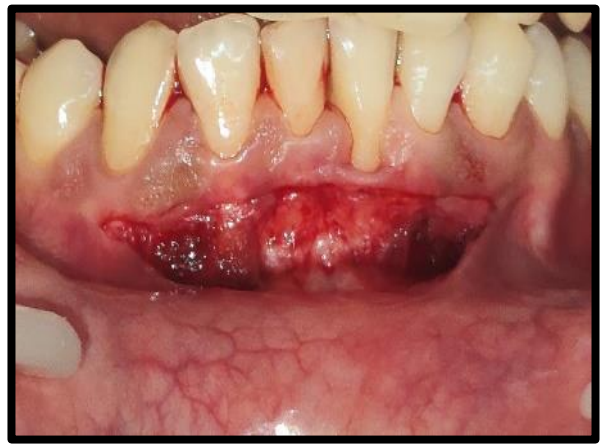

SHARP DISSECTION DONE BY ELEVATING PARTIAL THICKNESS FLAP 3-4 MM



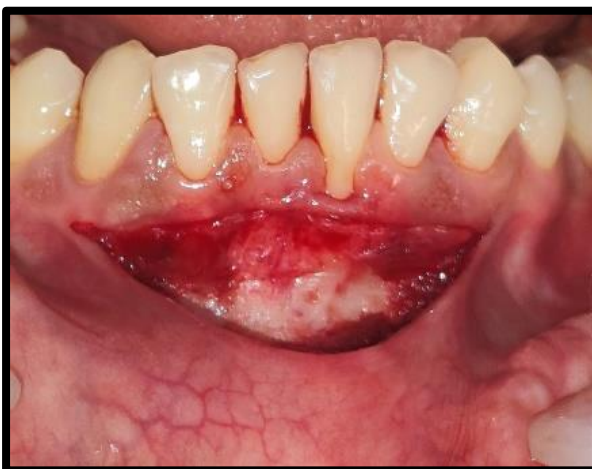

A FULL THICKNESS FLAP REFLECTED



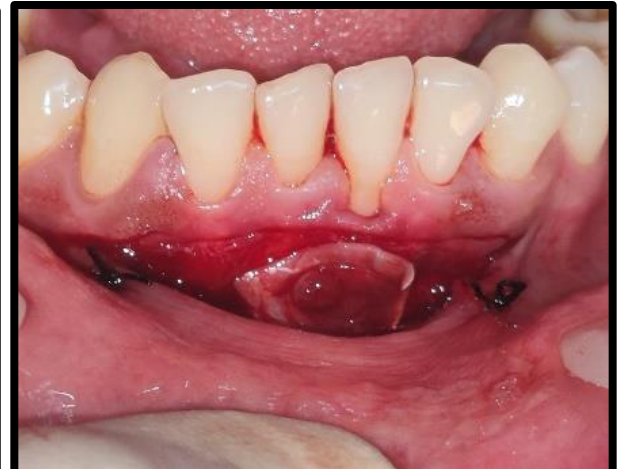

PERIOSTEAL SUTURING DONE AND PRF PLACED



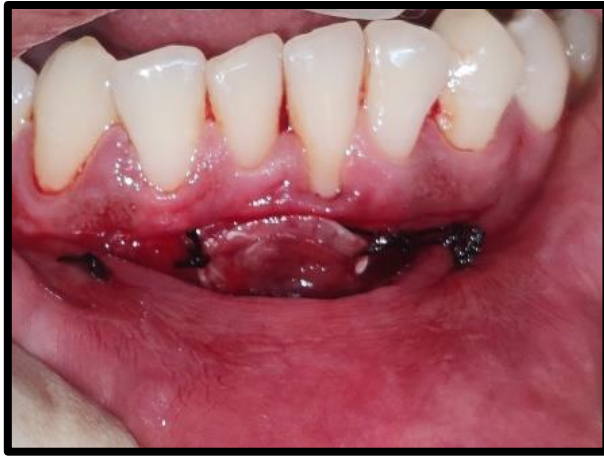

**PRF SUTURED BY
INTERUPTED SUTURE**



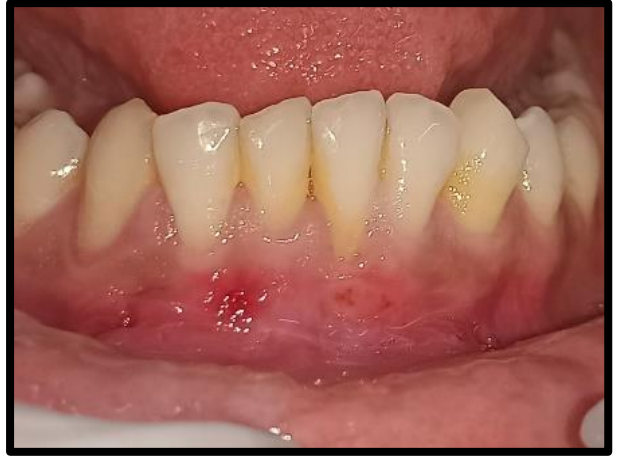

12 DAYS FOLLOW UP



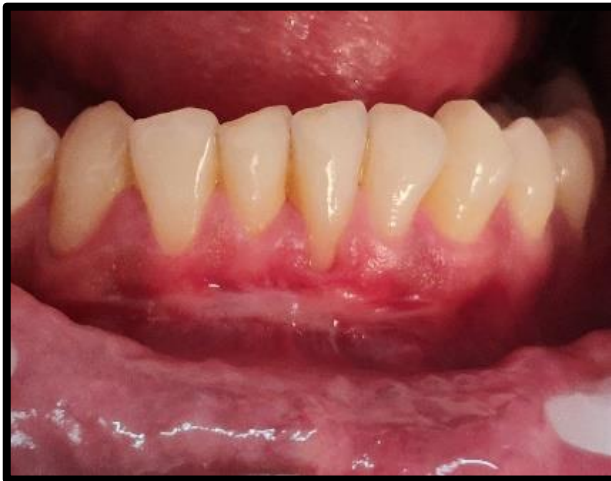

1 MONTH FOLLOW UP



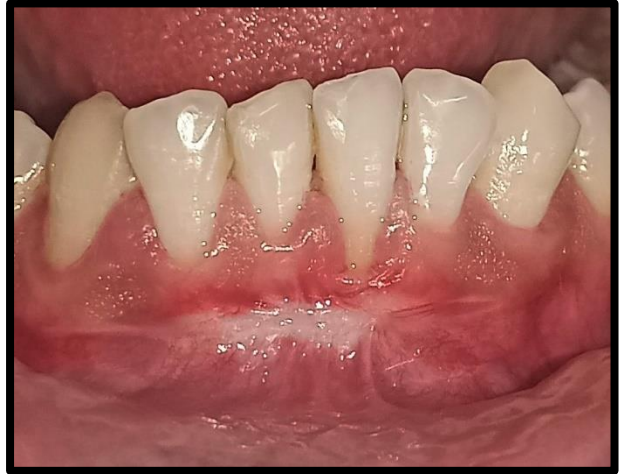

3 MONTHS FOLLOW UP



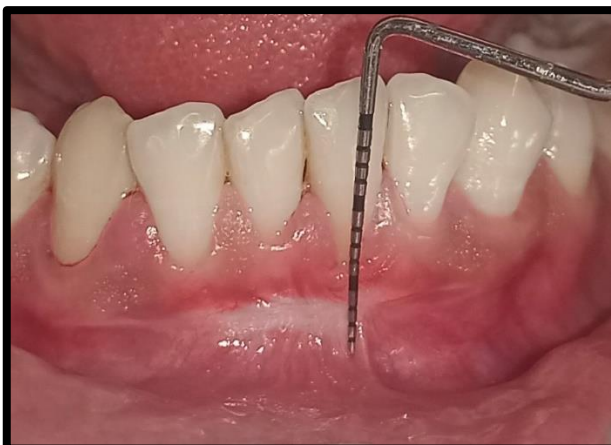

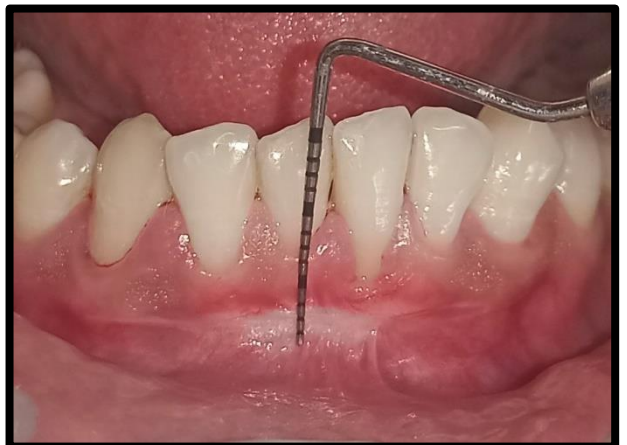

**3 MONTH FOLLOW UP- INCREASE VESTIBULAR
DEPTH**