

Name: - Shaikh Shainaz

Age/Sex- 20 years/ Female

OPD: 151629

Diagnosis: - Skeletal Class I with horizontal growth pattern

Angle's Class I with crowding in upper and Lower anteriors

Treatment Plan: - Extraction of all first premolars

Treatment mechanics: - Pre-adjusted Edgewise

Appliance (MBT 0.022 X 0.028" slot) Retraction using frictional mechanics.



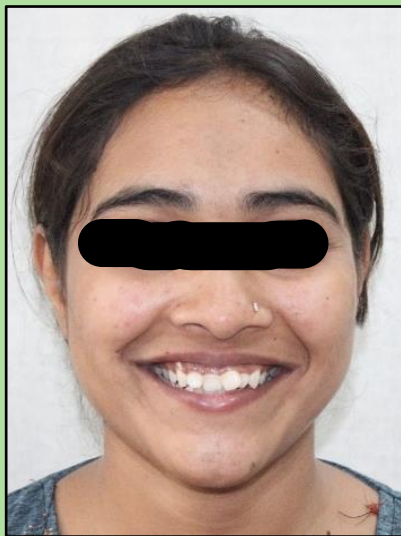

Pre- Treatment



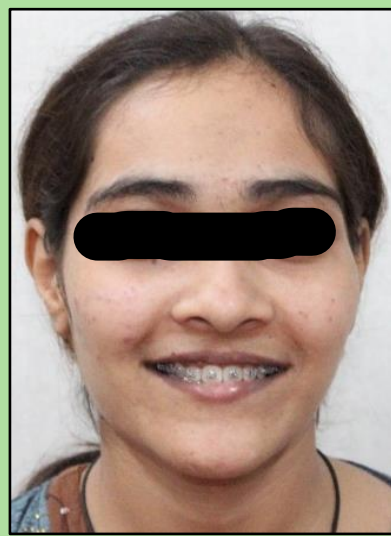

Current Status

Department of Orthodontics and Dentofacial Orthopaedics