

Name: - Sanskruti Kamble

Age/Sex- 12 Years/ Female

OPD: 117558

Diagnosis: - Skeletal Class I with horizontal growth pattern

Angle's Class II div 2 malocclusion

Treatment Plan: - Non extraction, Maxillary molar distalization Using pendulum appliance. Surgical exposure for impacted upper right permanent canine

Treatment mechanics: - Pre-adjusted Edgewise Appliance (MBT 0.022 X 0.028"slot)



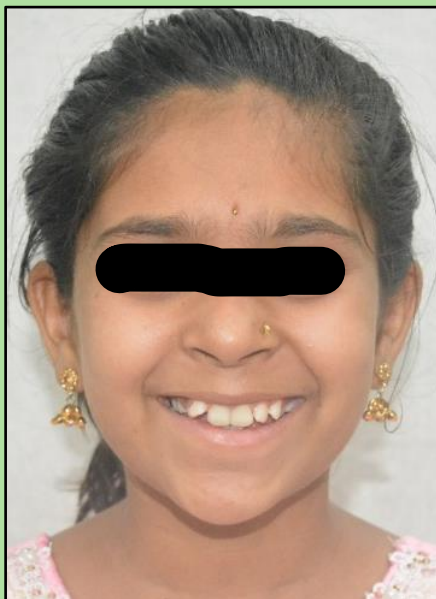

Pre- Treatment



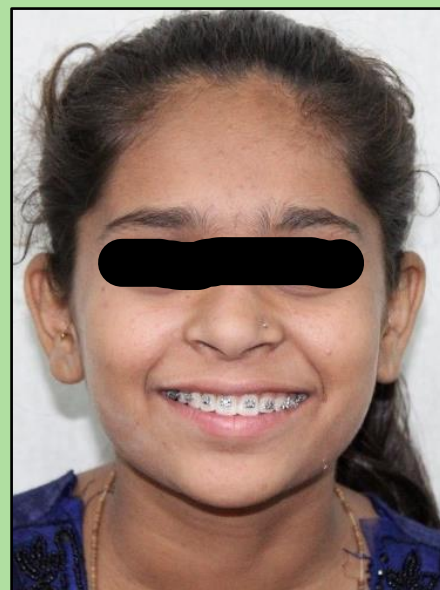

Current Status

Department of Orthodontics and Dentofacial Orthopaedics