

Name: - Ram Devghunade

Age/Sex- 11 years/ Male

OPD:79867

Diagnosis: - Skeletal Class II with horizontal growth pattern

Angle's Class II div 1 malocclusion

Treatment Plan: - Non-extraction, Mandibular advancement with myofunctional therapy

Treatment mechanics: - Twin block appliance followed by fixed mechanotherapy with pre-adjusted Edgewise Appliance (MBT 0.022 X 0.028" slot)



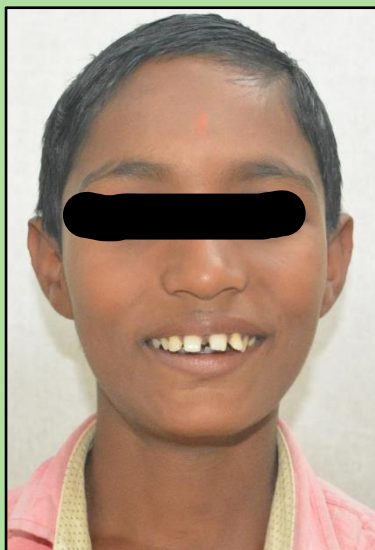

Pre- Treatment



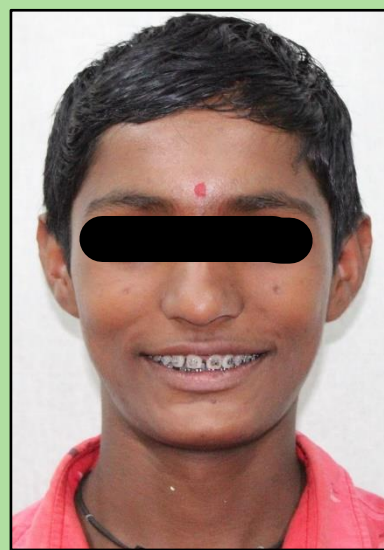

Current Status

Department of Orthodontics and Dentofacial Orthopaedics