

Name: - Pallavi Pawar

Age/Sex- 17 Years/ Female

OPD: 114565

Diagnosis: - Skeletal Class I with horizontal growth pattern

Angle's Class I malocclusion with bimaxillary Proclination

Treatment Plan: - Extraction of all first premolars

Treatment mechanics: - Pre-adjusted Edgewise appliance (MBT 0.022 X 0.028" slot) Retraction using frictional mechanics



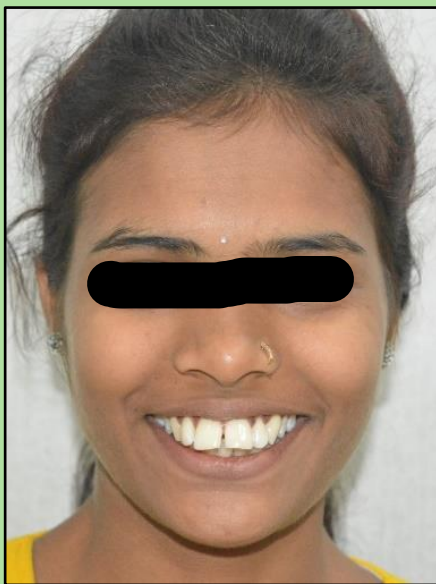

Pre- Treatment



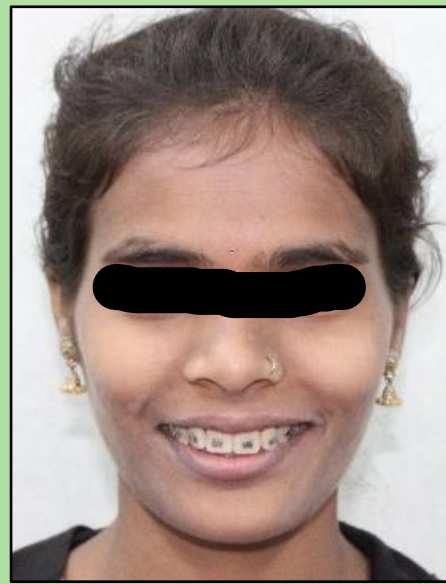

Current Status

Department of Orthodontics And Dentofacial Orthopaedics