

Name: - Naval Khureshi

Age/Sex- 21 years/ Female

OPD: 108066

Diagnosis: - Skeletal Class I with average growth pattern

Angle's Class I malocclusion with retained deciduous upper left and right canine.

Treatment Plan: - Non extraction treatment.

Surgical exposure for impacted upper right and left permanent canine.

Treatment mechanics: - Pre-adjusted Edgewise Appliance (MBT 0.022 X 0.028" slot)



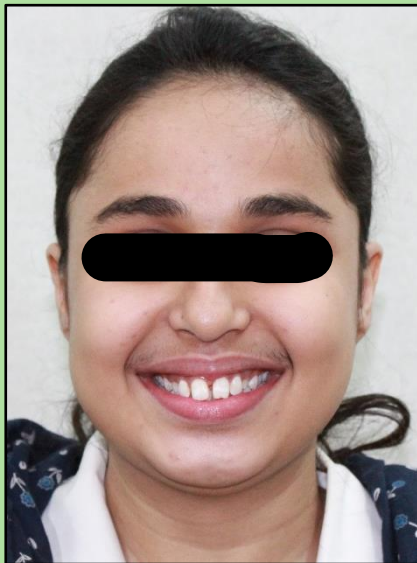

Pre- Treatment



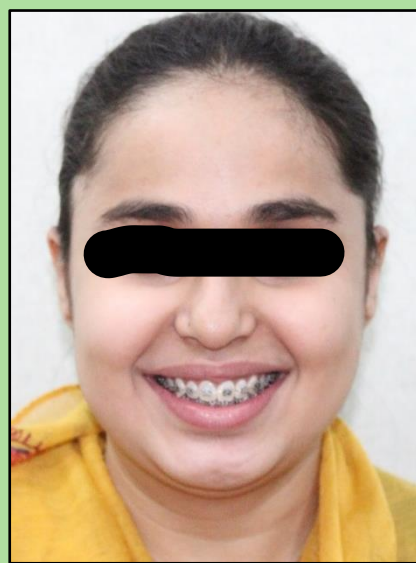

Current Status

Department of Orthodontics and Dentofacial Orthopaedics