

MODIFIED FRENECTOMY

PATIENT NAME: Ms. N.M.

AGE: 21

GENDER: F

OPD NO: 219169

DIAGNOSIS: Generalized Dental biofilm induced gingivitis in an intact periodontium with mucogingival deformities and condition with aberrant frenal attachment (Papilla penetrating) with maxillary labial frenum.

TREATMENT DONE: Modified frenectomy done with maxillary labial frenum



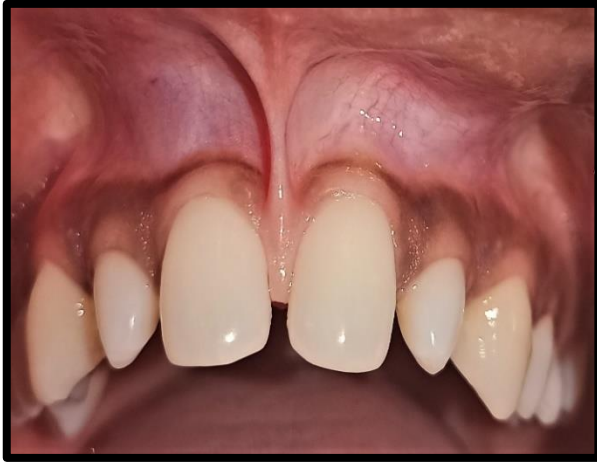

**FRONTAL VIEW OF MAXILLARY
LABIAL FRENUM**



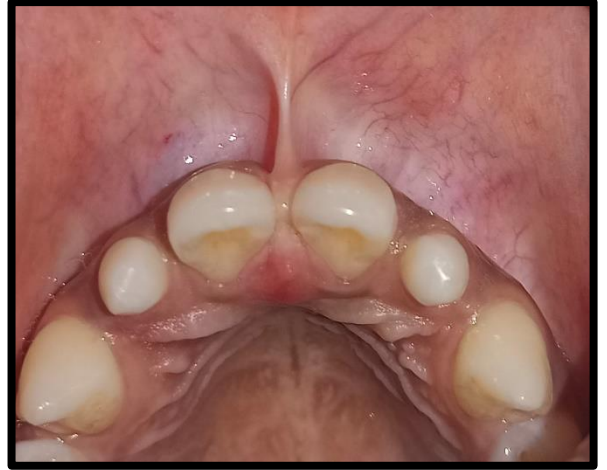

**PAPILLA PENETRATING
FRENUM**



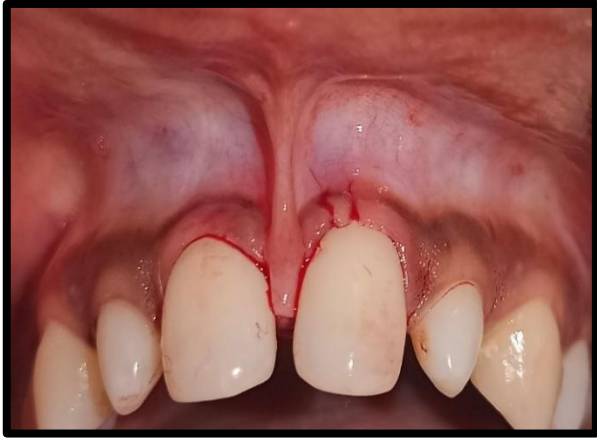

**SULCULAR INCISION GIVEN
ON BUCCAL ASPECT**



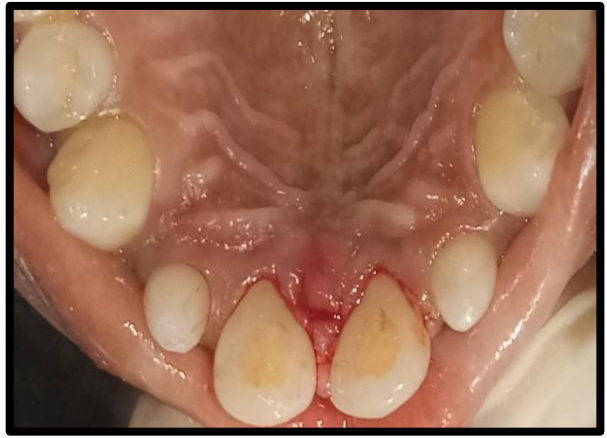

**SEMICIRCULAR INCISION ON
PALATAL ASPECT**



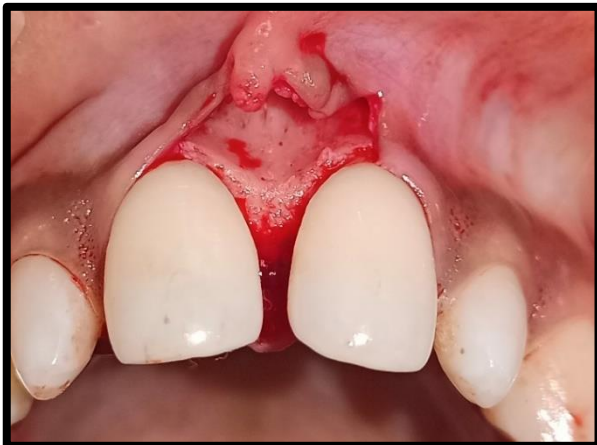

**FLAP REFLECT AND DESECT
FIBER ATTACHMENT**



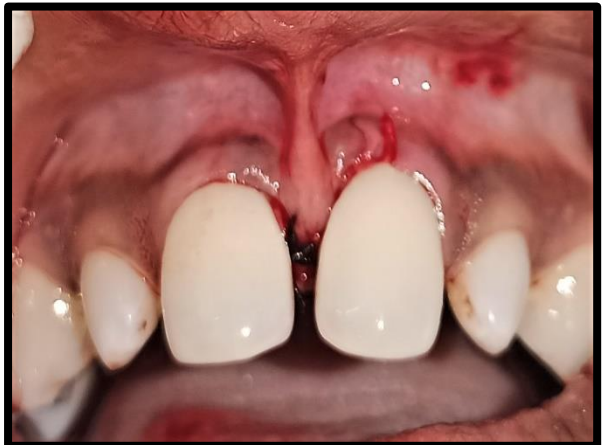

**FLAP SUTURED ON PALATAL
SIDE**



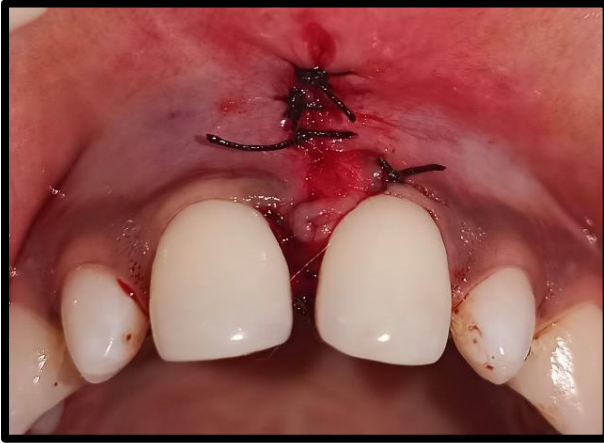

INCISED FRENUM SUTURED



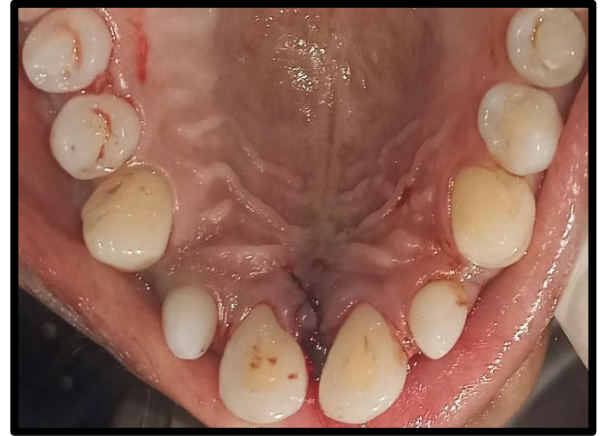

SUTURE ON PALATAL SIDE



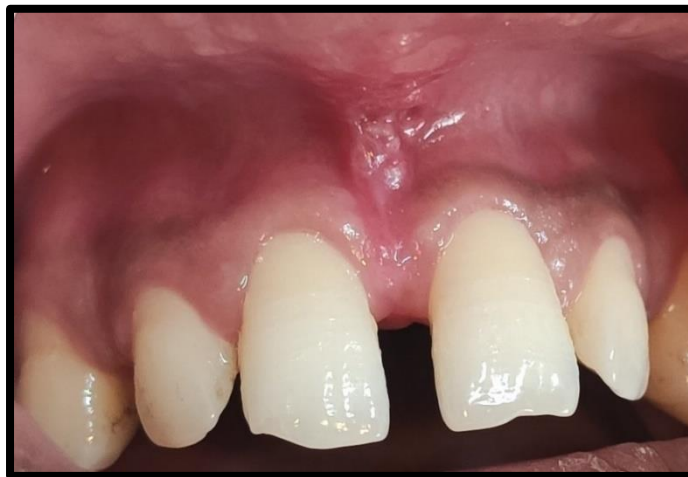

AFTER SUTURE REMOVAL