

# **DOUBLE PAPILLA ENVELOPE WITH CONNECTIVE TISSUE GRAFT**

**PATIENT NAME:** Mrs. S. S.

**AGE:** 32

**GENDER:** F

**OPD NO:** 224166

**DIAGNOSIS:** Generalized dental biofilm induced gingivitis in an intact periodontium with mucogingival deformity and condition with gingival recession RT 1 with 31.

**TREATMENT DONE:** Double Papilla Flap with connective tissue graft with 31.



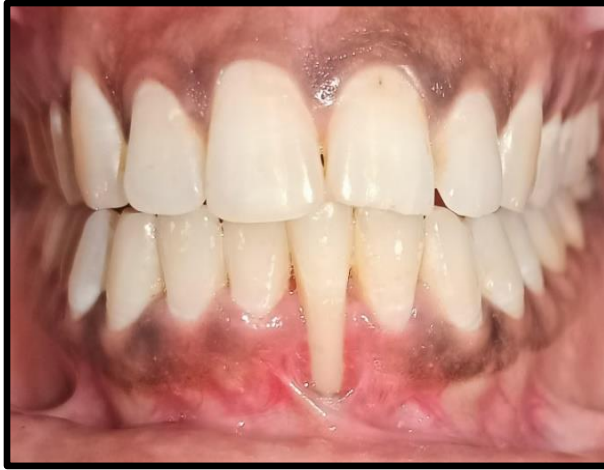

**FRONTAL VIEW**



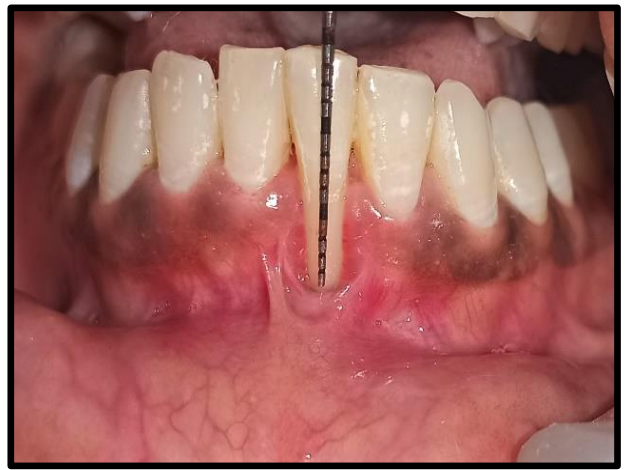

**RECESSION DEPTH = 7 MM**



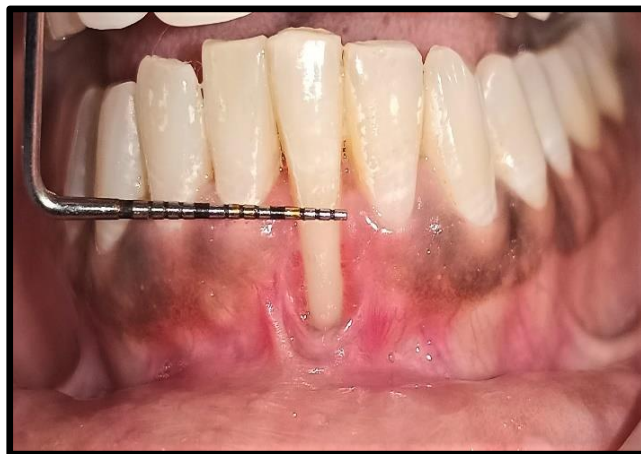

**RECESSION WIDTH = 3 MM**



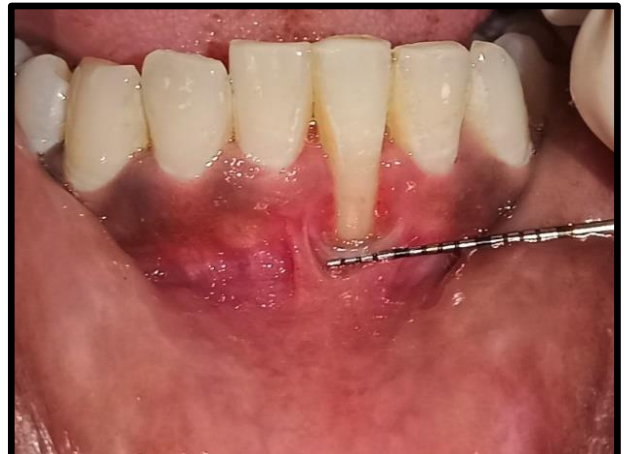

**ROLL PROBE TEST**



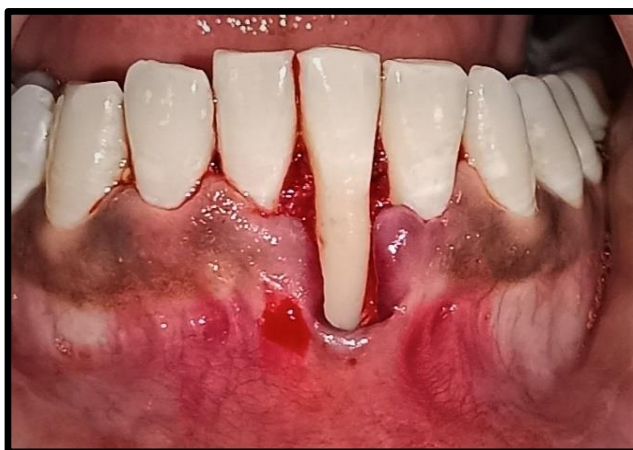

**AFTER GIVING SULCULAR AND  
PAPILLARY INCISIONS**



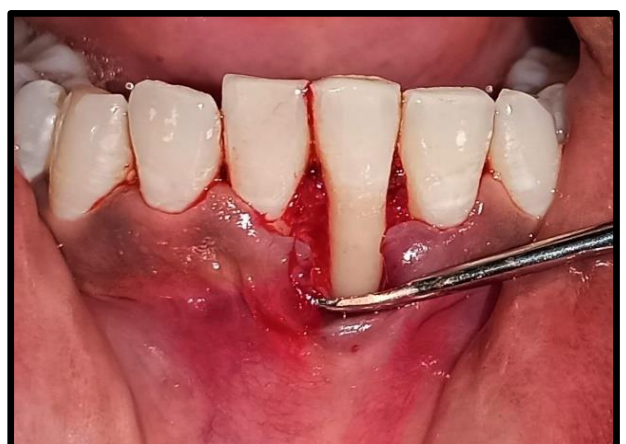

**FULL THICKNESS FLAP  
REFLECTED TO CREATE AN  
ENVELOPE**



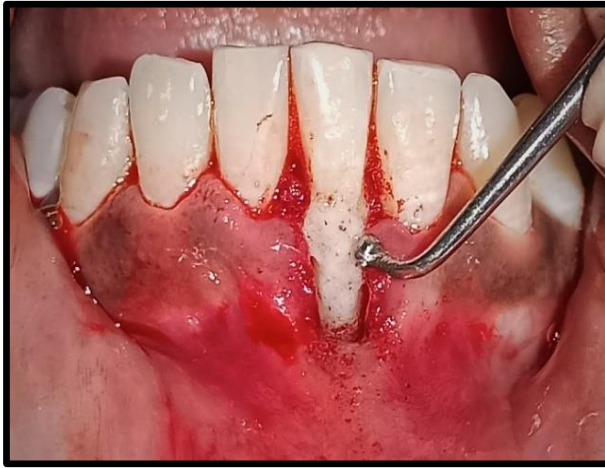

**ROOT CONDITIONING DONE WITH EDTA**



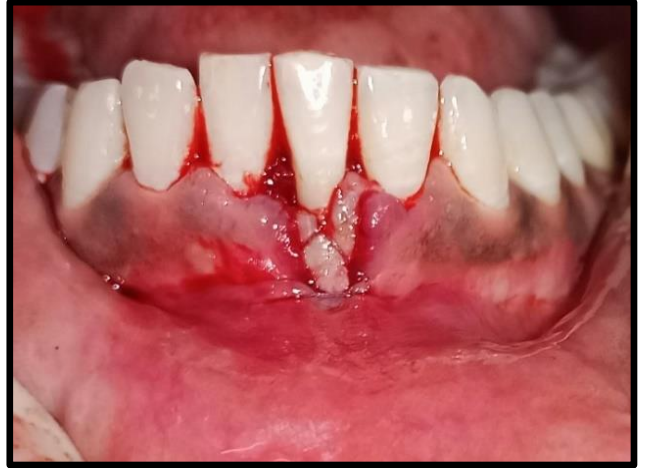

**GRAFT STABILIZATION**



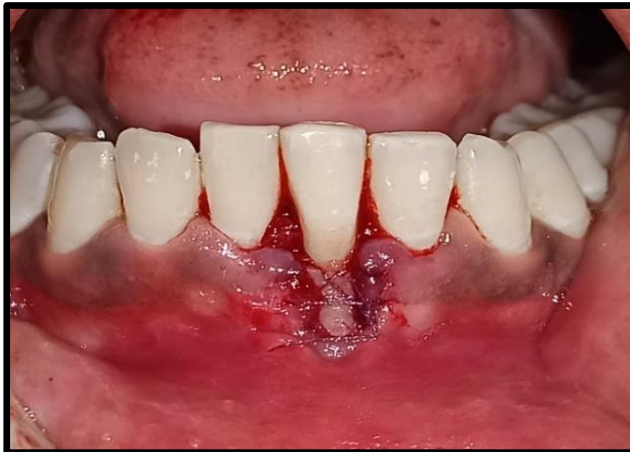

**APPROXIMATE THE MESIAL AND DISTAL MARGINS OF THE RECESSION DEFECT BY SUTURE**



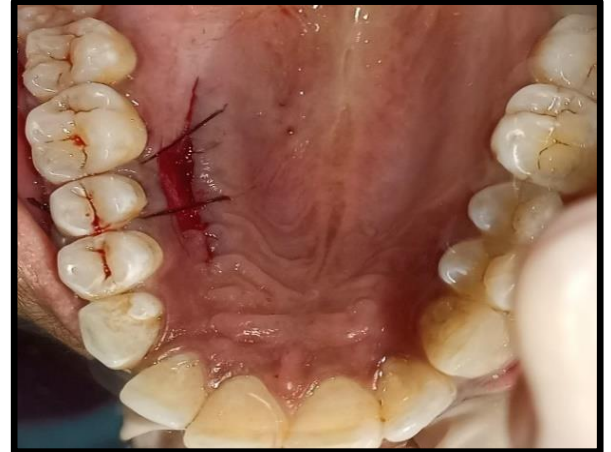

**SUTURE PLACEMENT AT DONAR SITE**



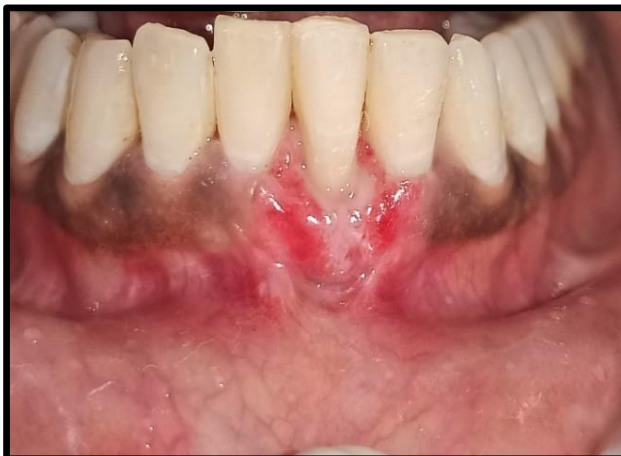

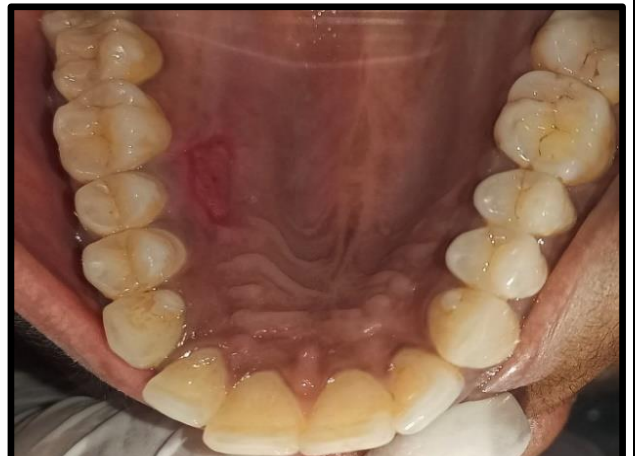

**POST-OPERATIVE 15 DAYS OF RECIPIENT AND DONAR SITE**



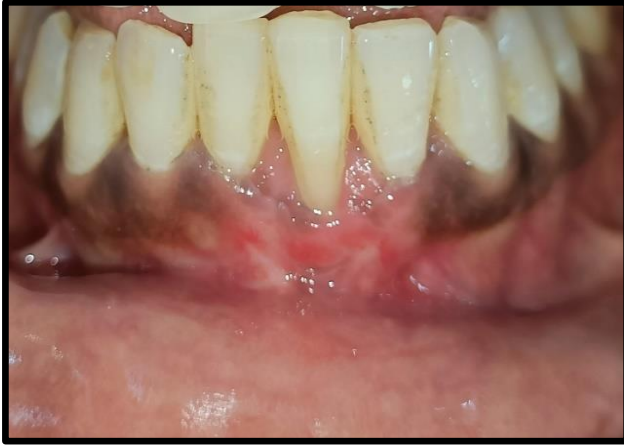

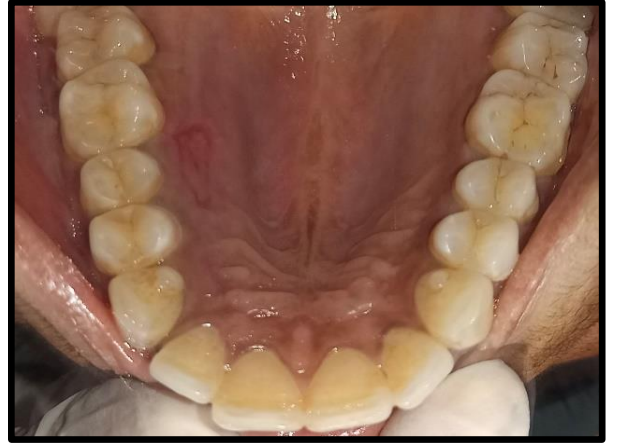

**1 MONTH FOLLOW UP**