

CORONALLY ADVANCED FLAP WITH CONNECTIVE TISSUE GRAFT

PATIENT NAME: Mr. M.S.

AGE: 32

GENDER: M

OPD NO: 233371

DIAGNOSIS: Generalized dental biofilm induced gingivitis in an intact periodontium with with mucogingival deformity and condition with gingival recession RT 1 with 41,31.

TREATMENT DONE: Coronally advanced Flap with connective tissue graft with 31,41.



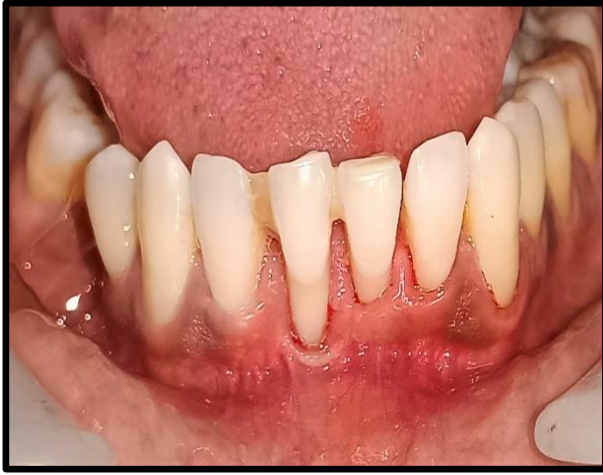

**MANDIBULAR FRONTAL
VIEW**



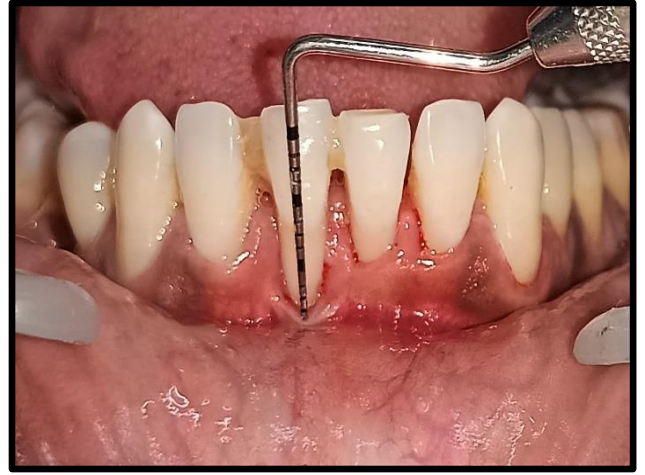

RECESSION DEPTH= 8 MM



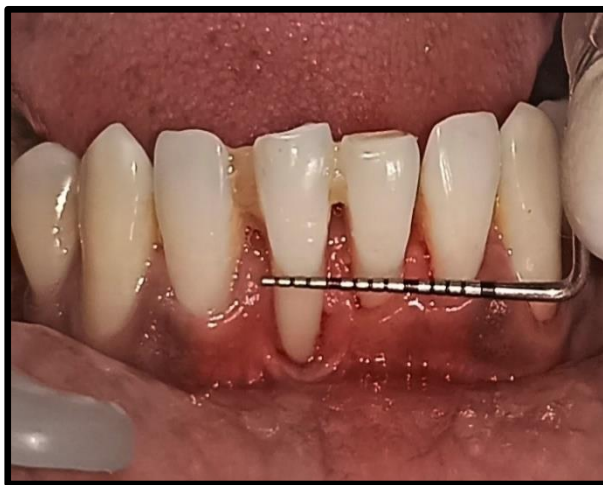

RECESSION WIDTH = 4MM



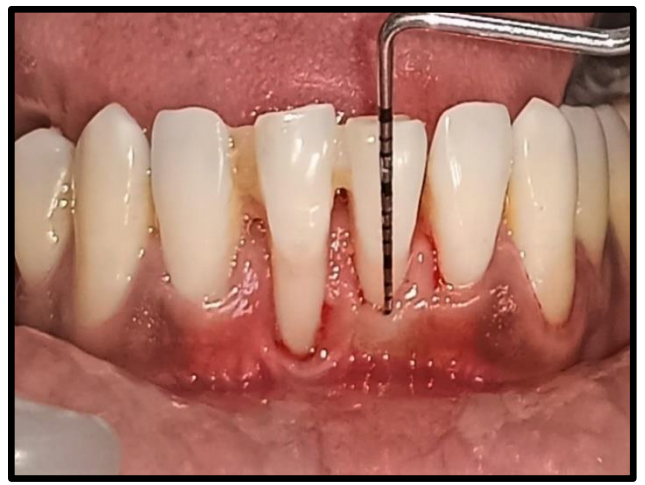

RECESSION DEPTH= 5 MM



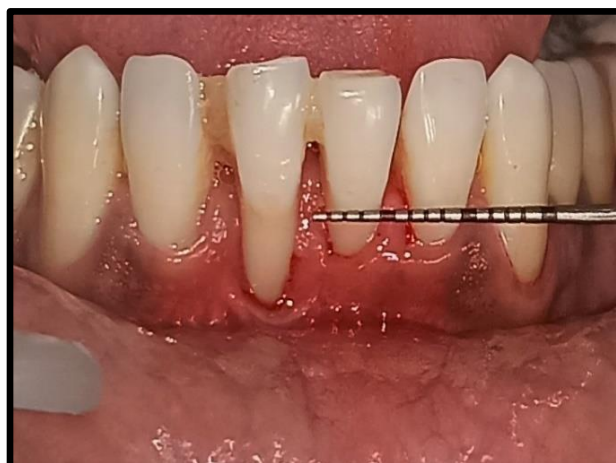

RECESSION WIDTH = 4MM



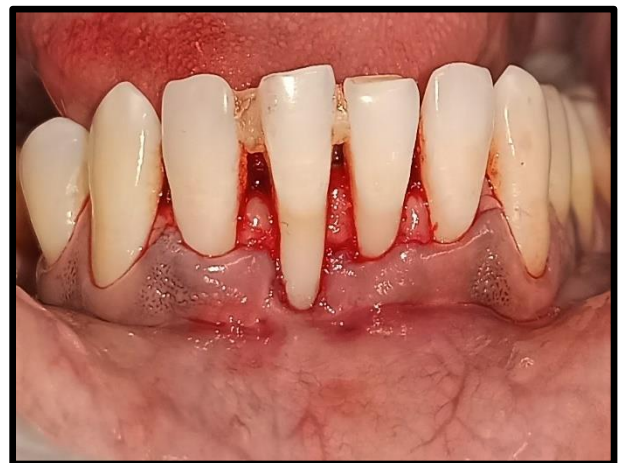

**HORIZONTAL INCISION GIVEN
WITH #15 BLADE AND SULCULAR
INCISION GIVEN WITH#12 BLADE**



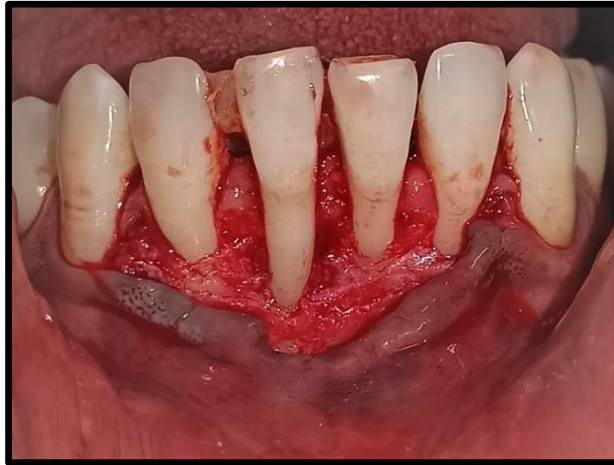

**SPLIT FULL THICKNESS
FLAP REFLECTED**



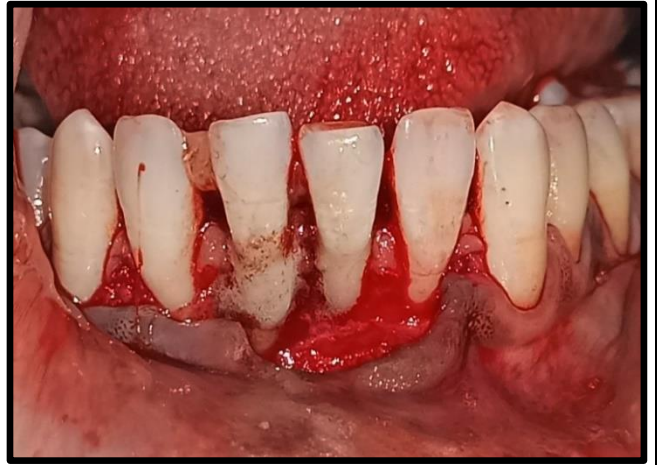

**ROOT CONDITIONING DONE
WITH EDTA FOR 2 MIN**



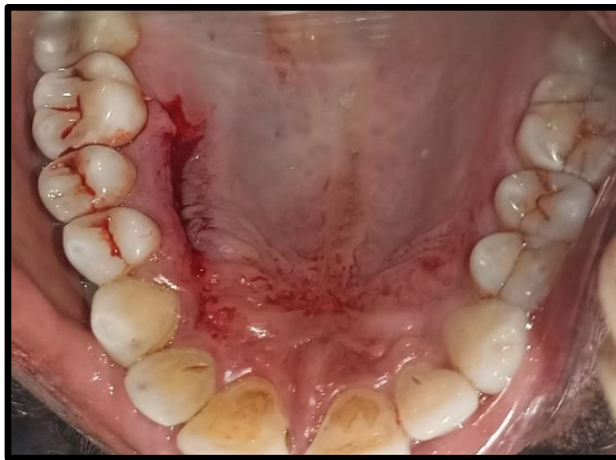

**GRAFT PROCURED FROM PALATE BY BRUNO'S TECHNIQUE BY GIVING
TWO HORIZONTAL INCISION AND STABILIZED AT RECIPIENT SITE**



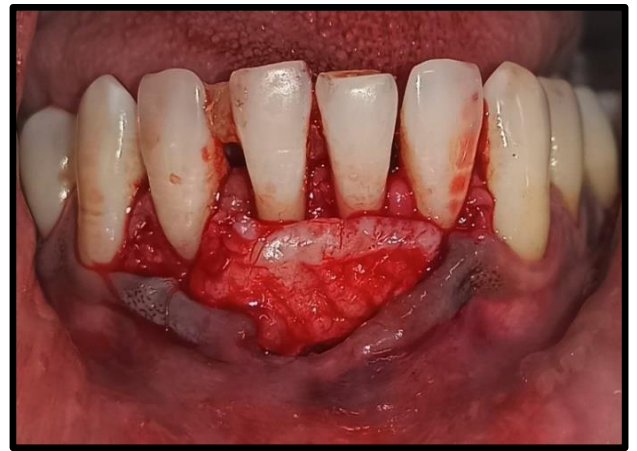

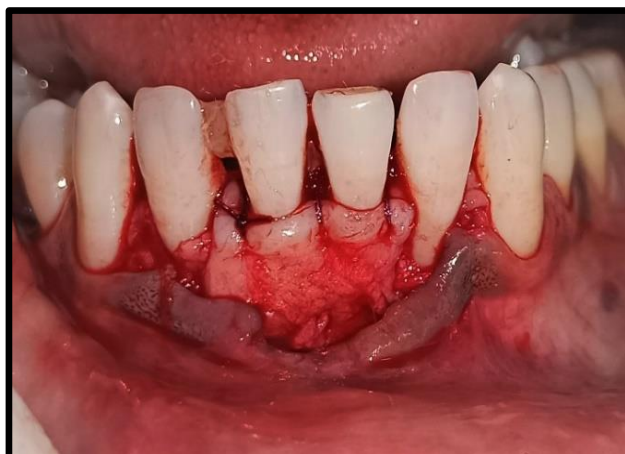

GRAFT STABILIZED BY SUTURE



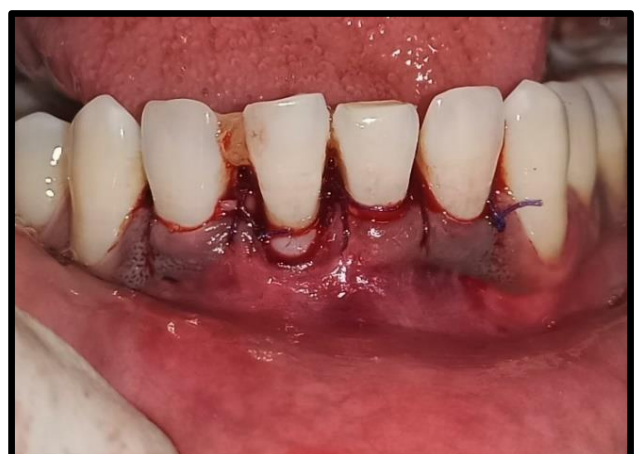

**SUTURE PLACEMENT AT
RECIPIENT**



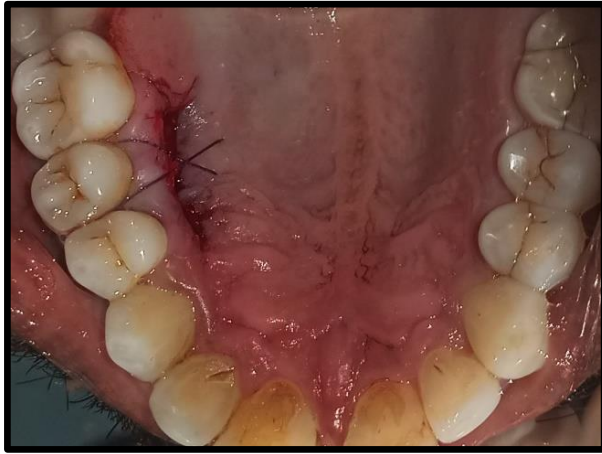

SUTURE PLACEMENT AT DONOR SITE



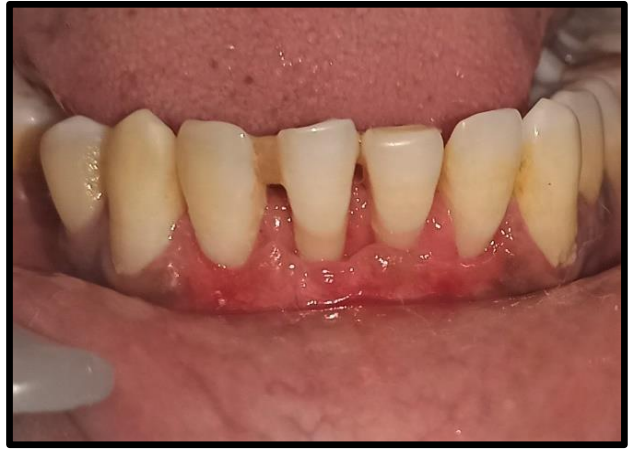

POST-OPERATIVE 15 DAYS AT RECIPIENT SITE



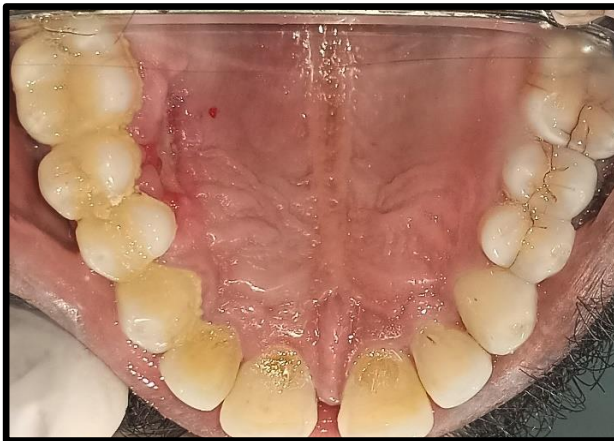

POST-OPERATIVE 15 DAYS AT DONOR SITE



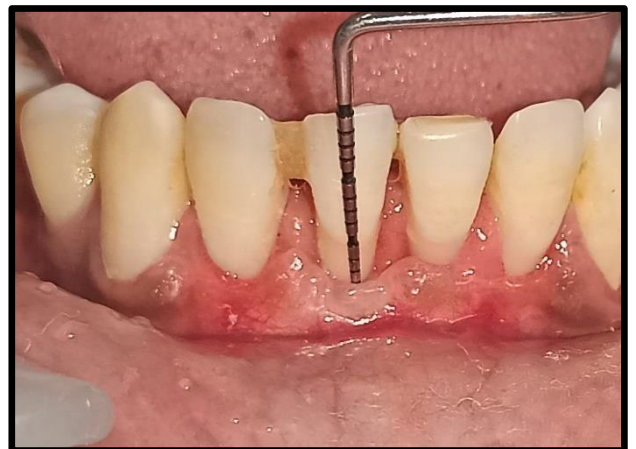

RECESSION DEPTH AFTER 1 MONTH